

Age: 20, Female, Caucasian

Long QRS

WPW

Abnormal ECG

AHA: None

Reviewer: Vic Froelicher MD - 4/14/2013

Heart Rate: 68.5 bpm RR: 876 msec
Duration (msec): P: 92 QRS:144 T:284 PR: 98 QT:428 QTc:443
P-R-T Axis(Deg): (8, -42, 106) QRS/T Spatial Angle: 140

	P Amp	Q Amp	Q Dur	R Amp	S Amp	S Dur	T Amp
V5	52	0	0	306	-547	81	589
aVF	36	-1831	134	0	0	0	823
V2	84	-100	37	857	-517	62	257
Mag	97			1943			1026

WPW: Prolonged QRS, short PR interval – Arrows point to most definite Delta waves.



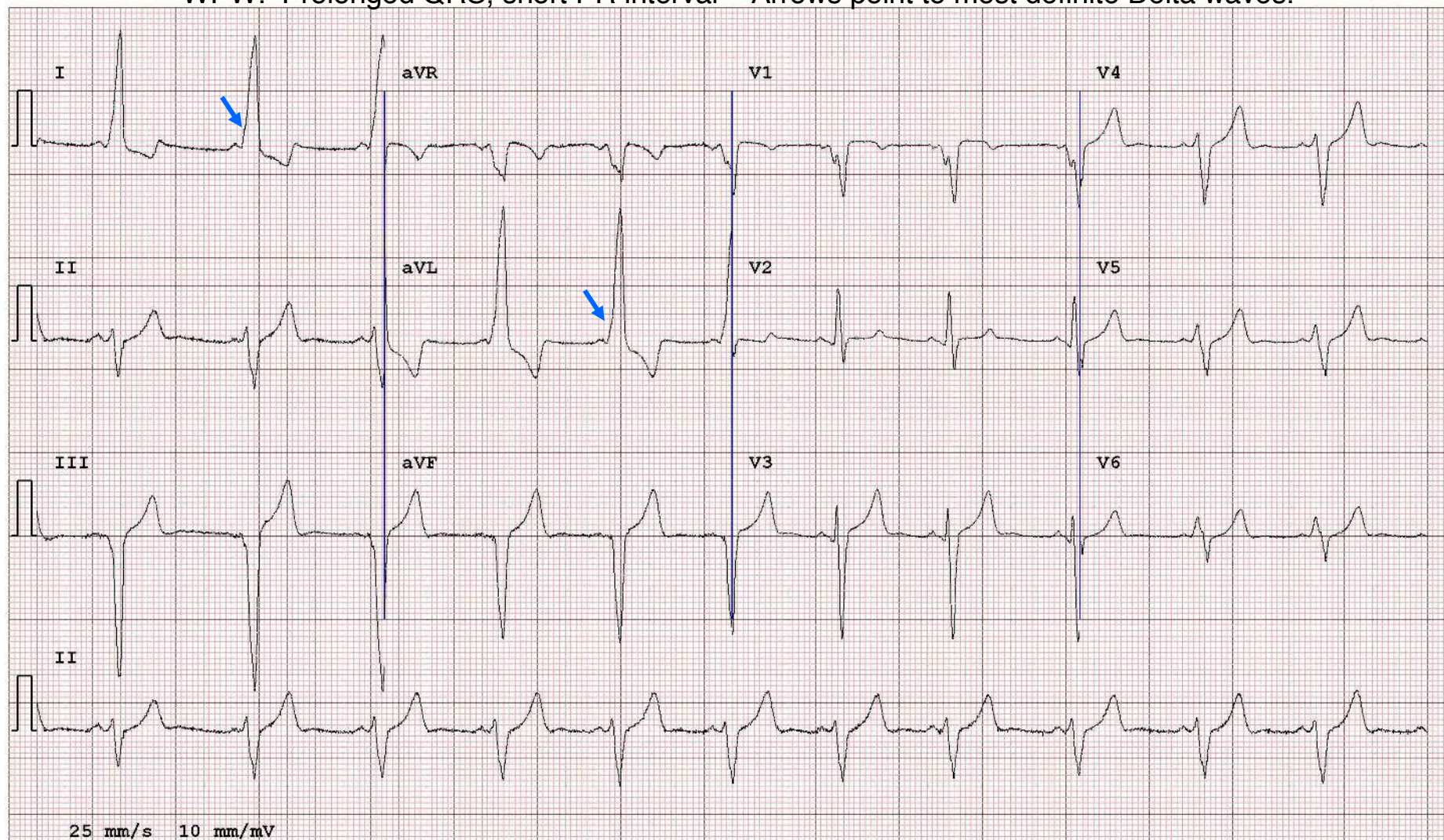

ECG-117