

Age: 17, Male, Caucasian

Long QRS

WPW

Abnormal ECG

AHA: Unknown

Reviewer: Vic Froelicher MD - 4/14/2013

Heart Rate: 69.5 bpm RR: 863 msec
Duration (msec): P: 94 QRS:160 T:278 PR:100 QT:438 QTc:455
P-R-T Axis(Deg): (-26, -25, 73) QRS/T Spatial Angle: 104

	P Amp	Q Amp	Q Dur	R Amp	S Amp	S Dur	T Amp
V5	48	0	0	2275	-140	39	354
aVF	-26	-540	138	0	0	0	356
V2	95	0	0	1158	0	0	181
Mag	104			2295			453

WPW: Prolonged QRS, short PR interval – Arrows point to most definite Delta waves.



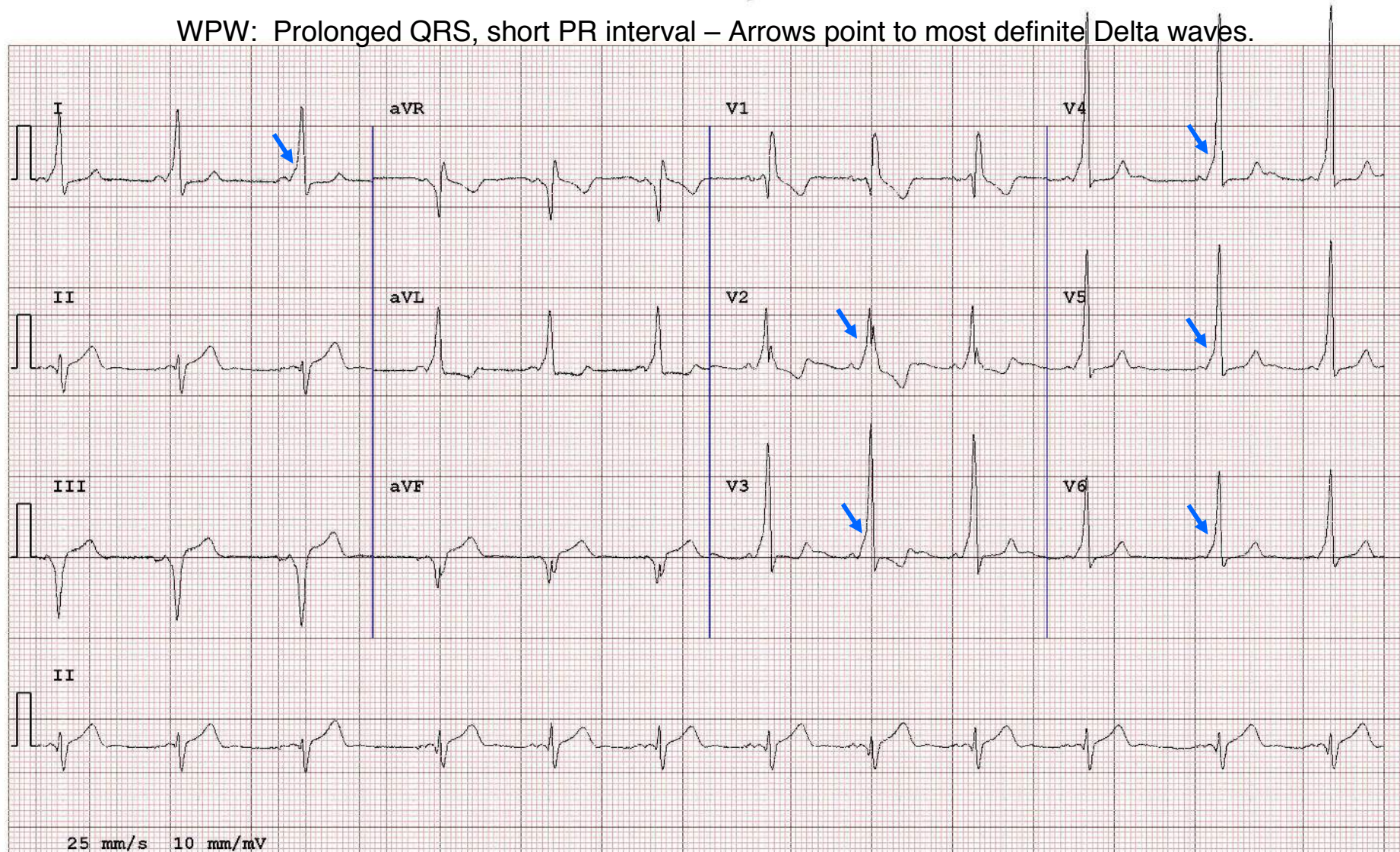

ECG-115