

Age: 23, Male, Caucasian
Right Axis Deviation

Abnormal ECG

AHA: None

Reviewer: Vic Froelicher MD - 4/14/2013

Heart Rate: 61.6 bpm RR: 975 msec
Duration (msec): P:106 QRS: 92 T:332 PR:162 QT:424 QTc:427
P-R-T Axis(Deg): (27, 153, 48) QRS/T Spatial Angle: 130

	P Amp	Q Amp	Q Dur	R Amp	S Amp	S Dur	T Amp
V5	93	-20	10	1146	-1064	40	710
aVF	83	0	0	642	-391	34	492
V2	168	0	0	1001	-3224	56	340
Mag	204			3364			879



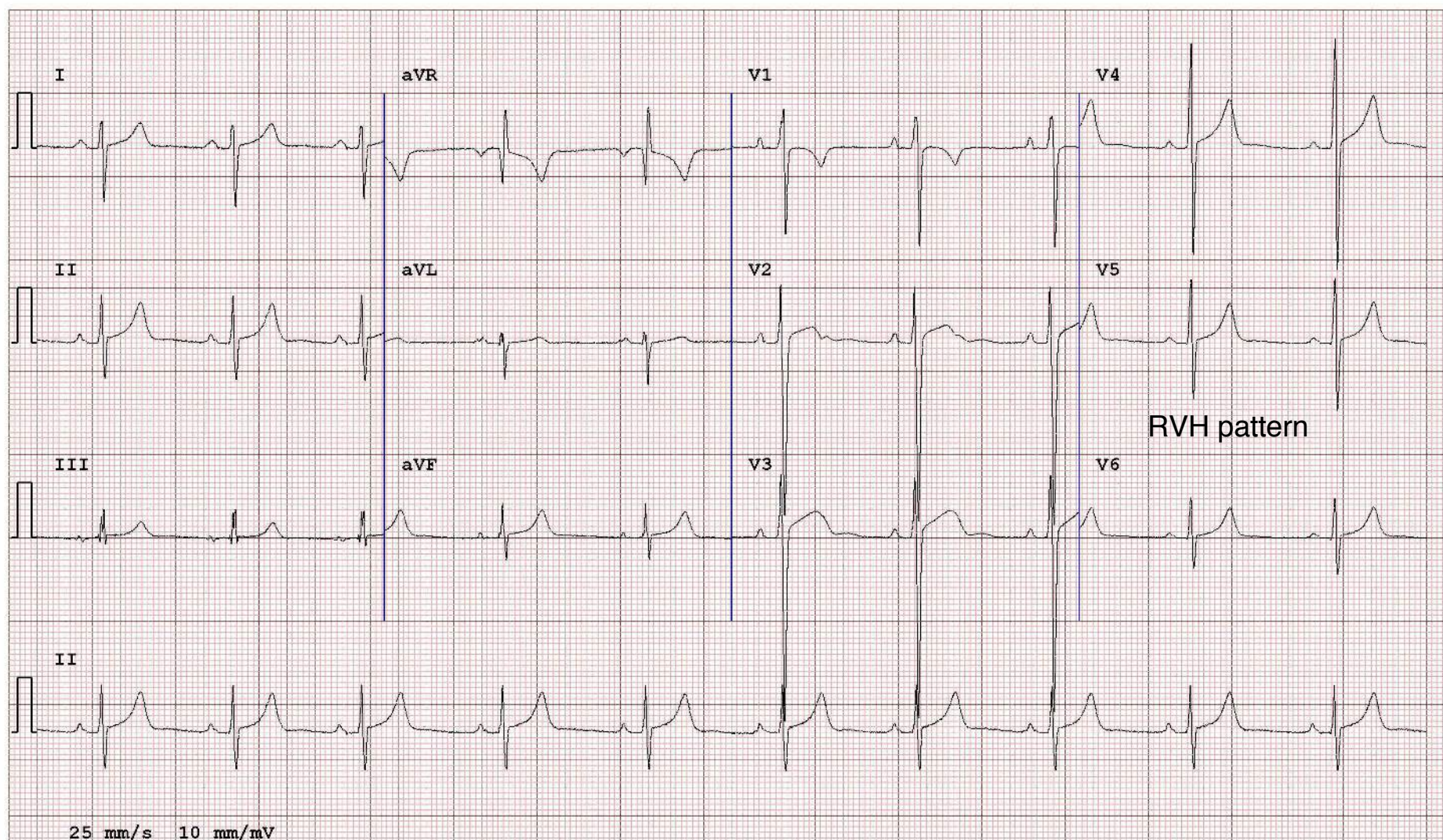

ECG-114